



MINNEAPOLIS HEART INSTITUTE

ECG Review

***Allina Cardiology Conference
2011***

William T. Katsiyannis MD, FACC, FHRS

*Cardiac Electrophysiology
Minneapolis Heart Institute
Abbott Northwestern Hospital*

40 yo with Palpitations



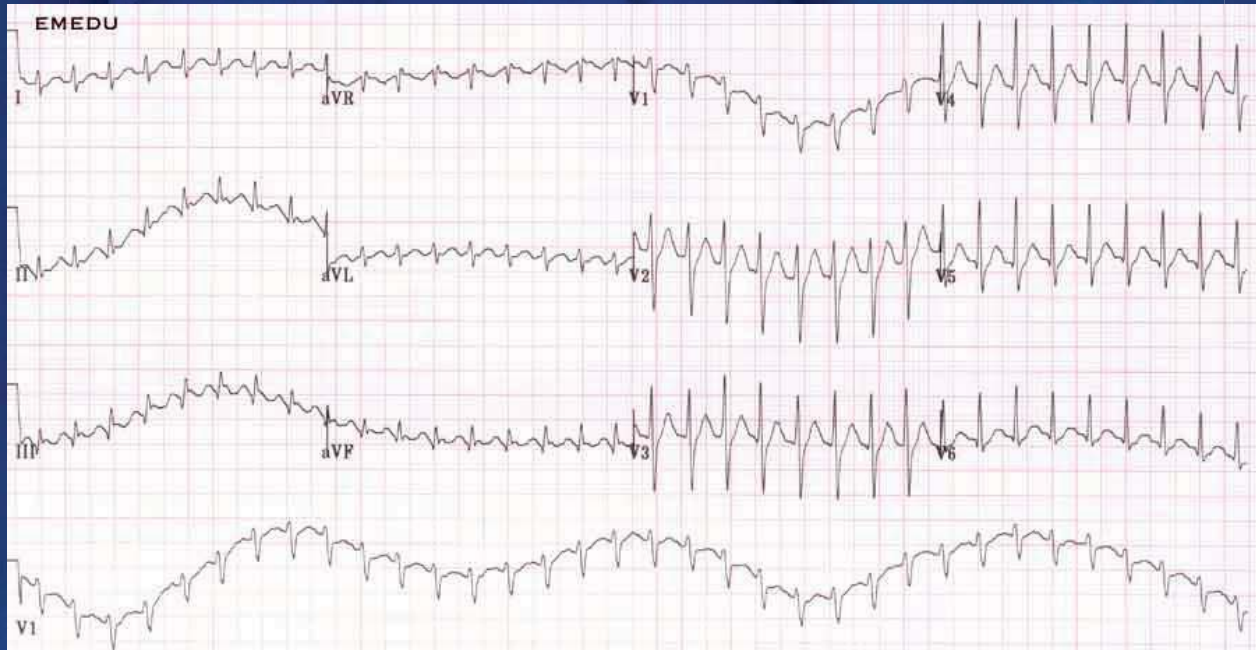

AVNRT

AV nodal reentry tachycardia

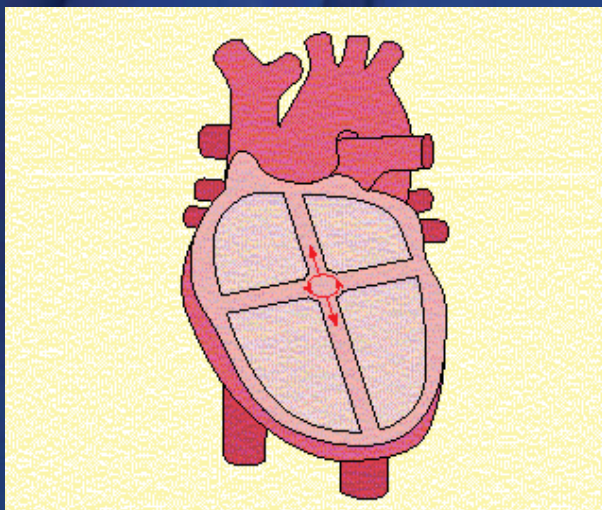

AVRT

AV reentry tachycardia



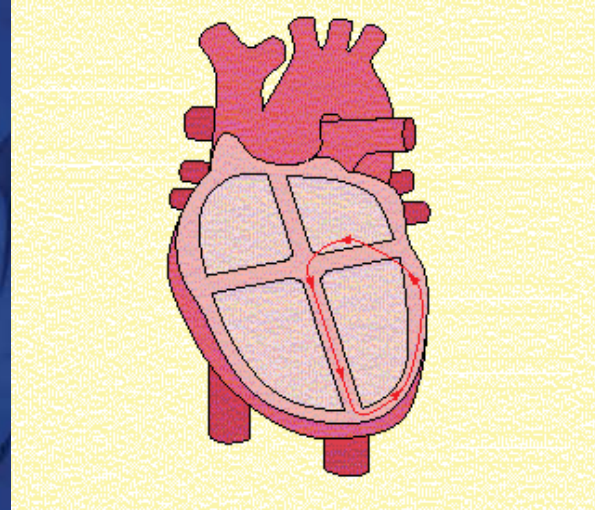

64 yo male with 1 hour of CP



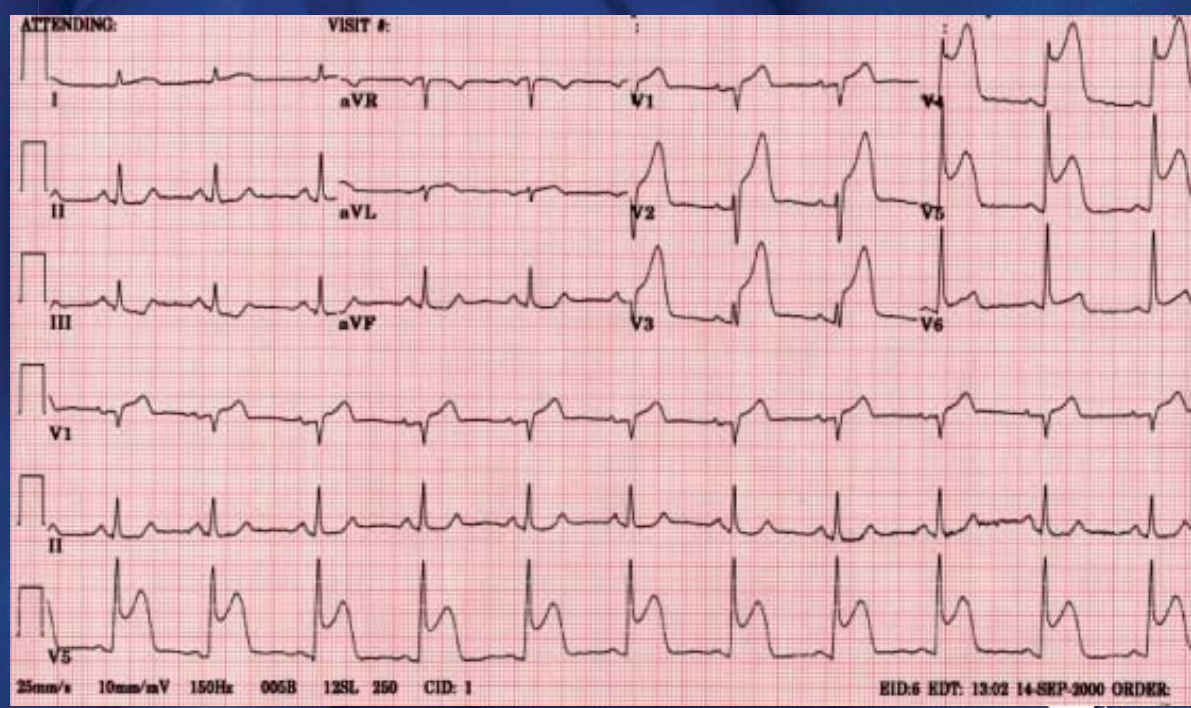

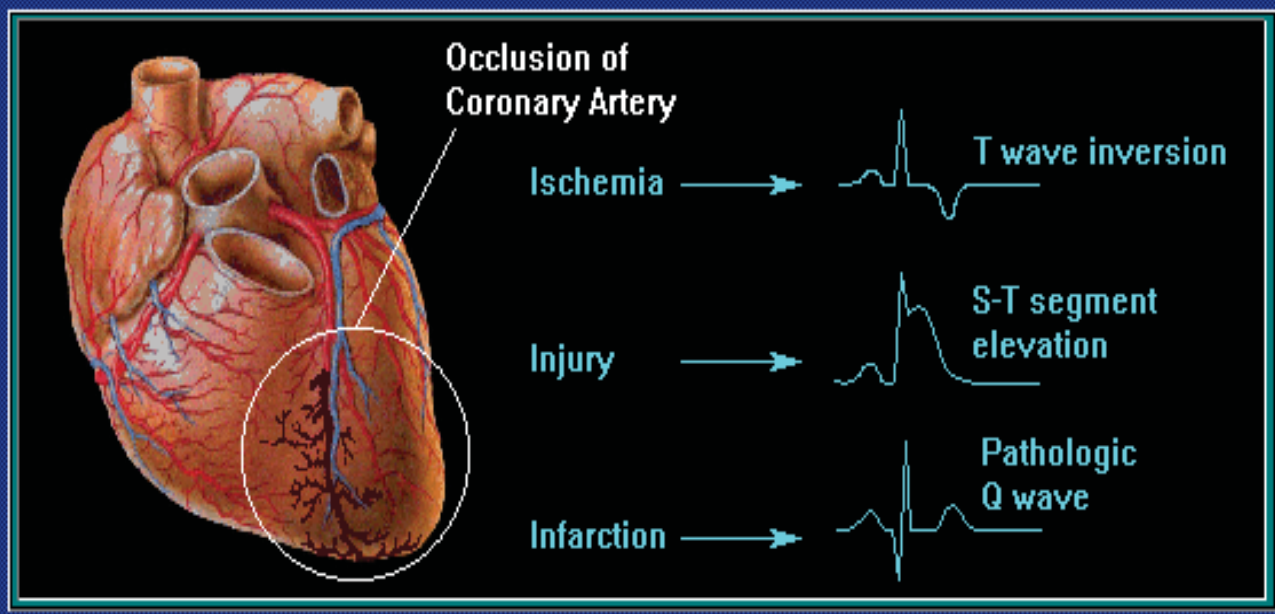

77 yo Female with Jaw Pain



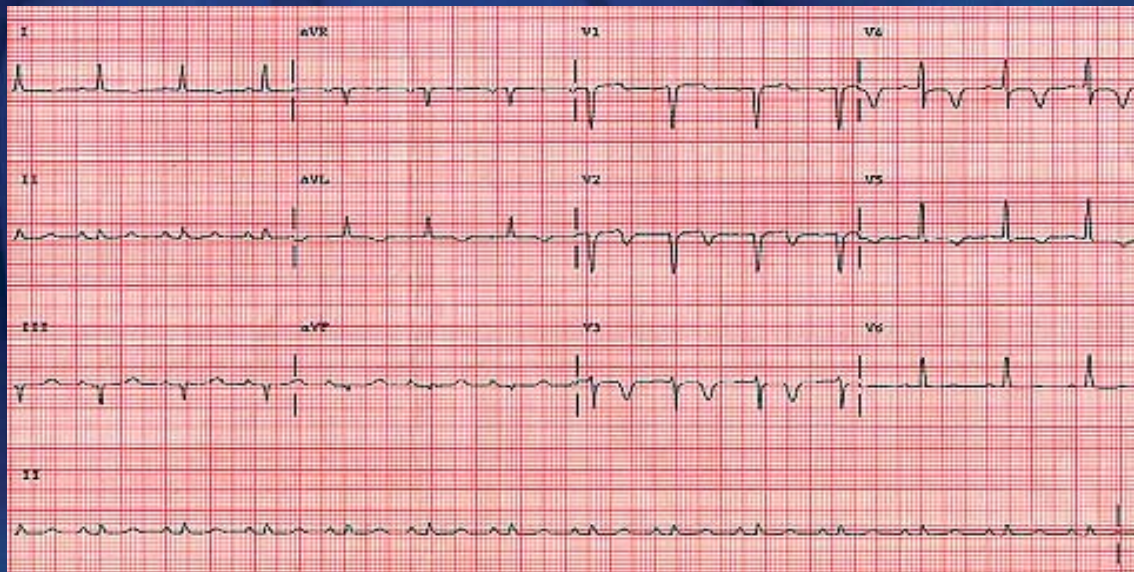

57 yo with palpitations



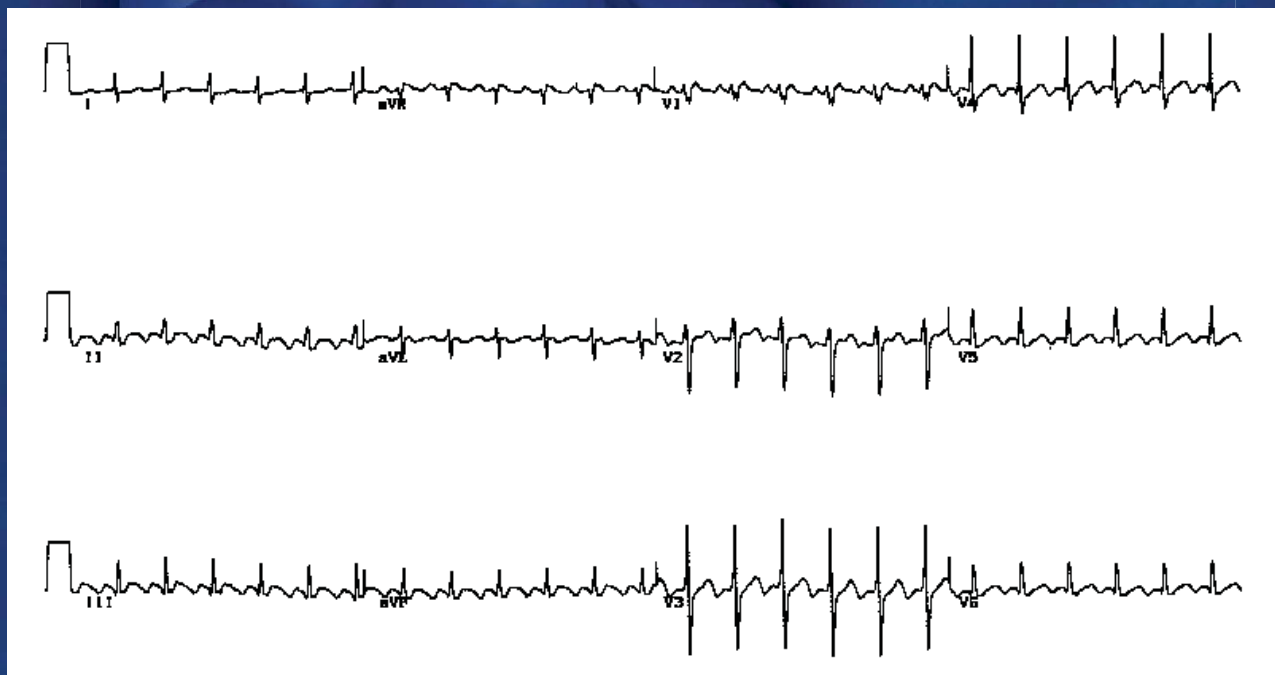

Response to Adenosine

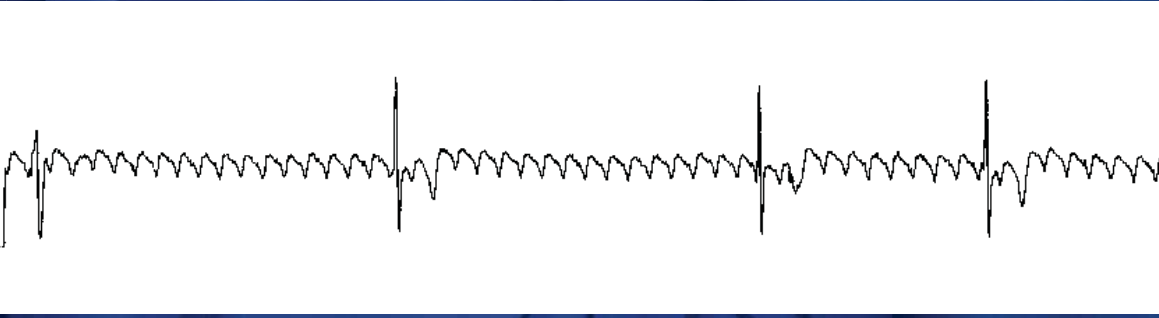

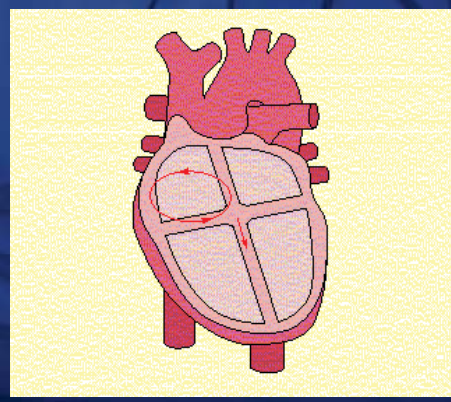

60 yo Female with Nausea and Epigastric Pain

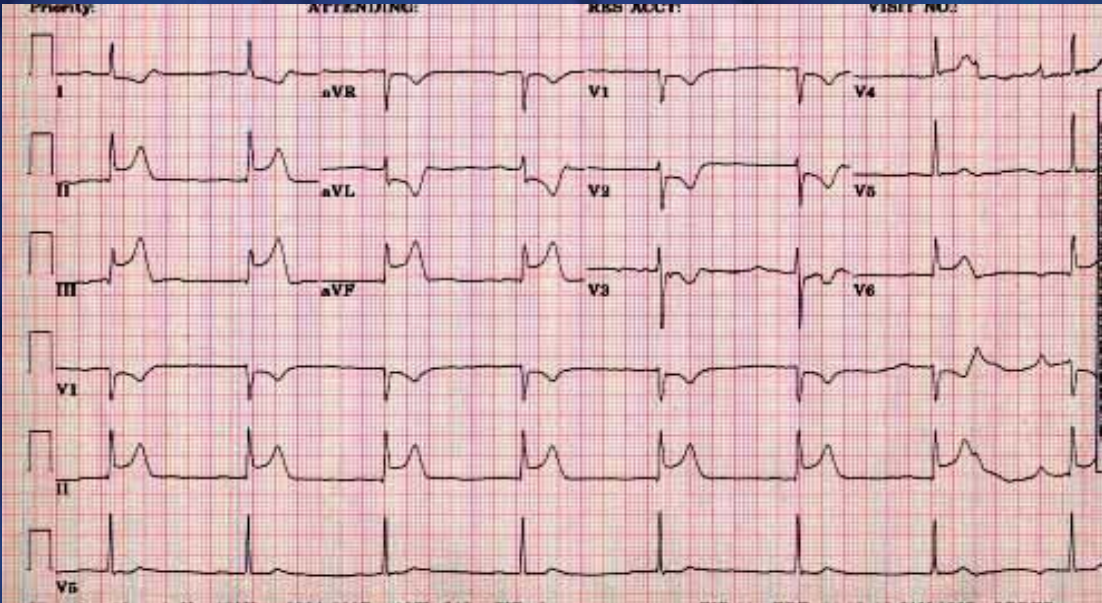

60 yo Female with Nausea and Epigastric Pain



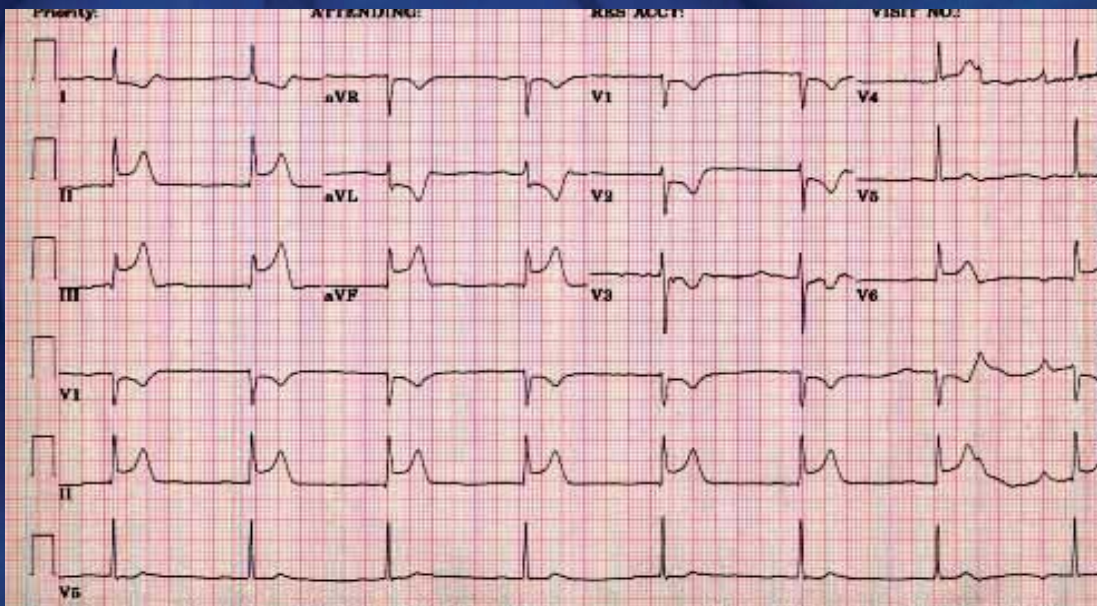

25 yo with syncope



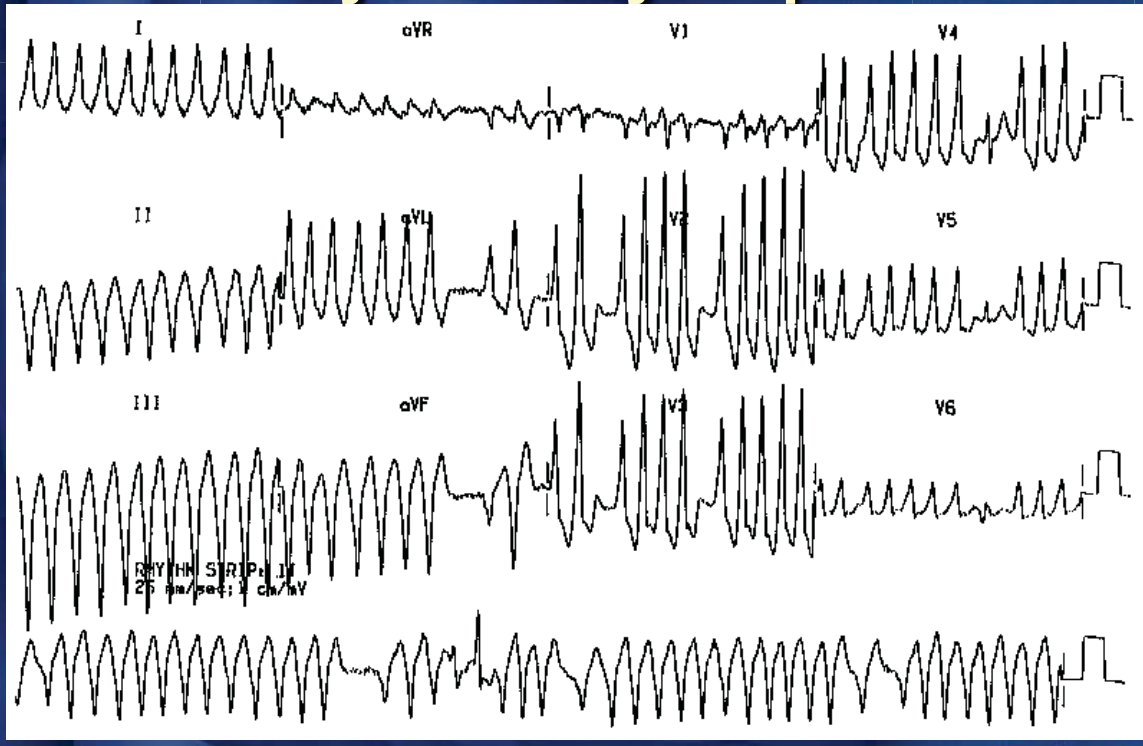

25 yo with Syncope

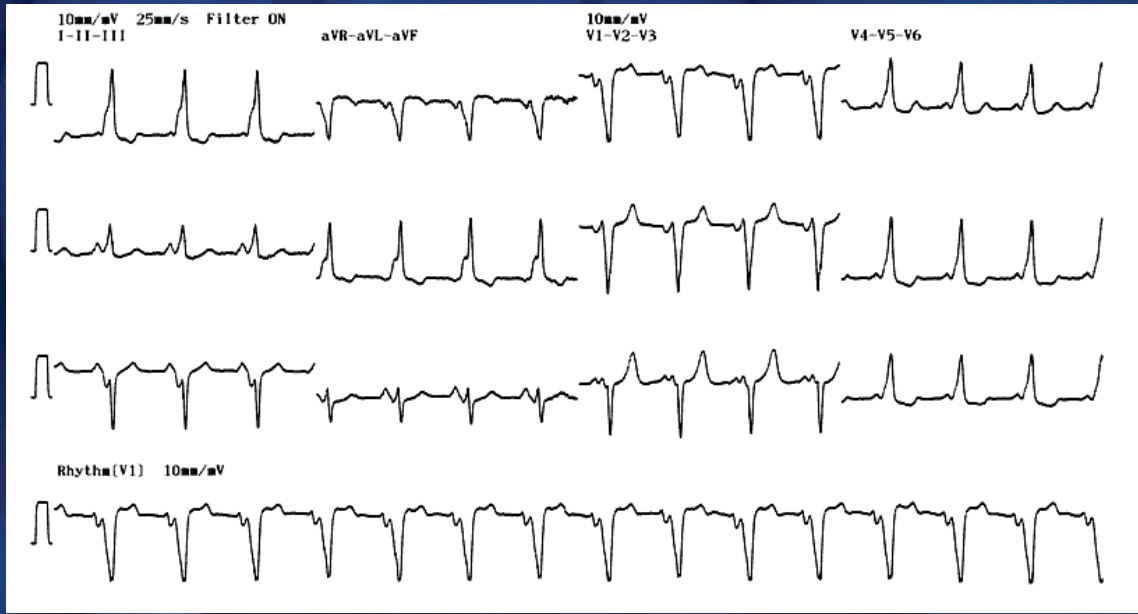

25 yo with syncope

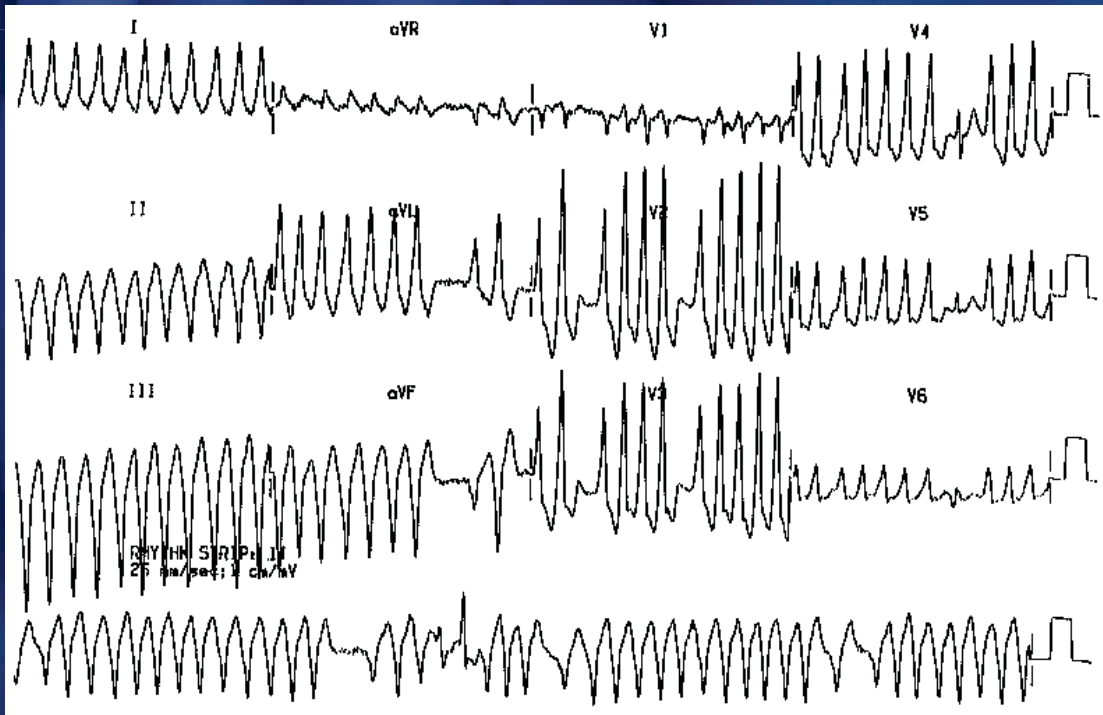

Wolff-Parkinson-White

Sinus Rhythm



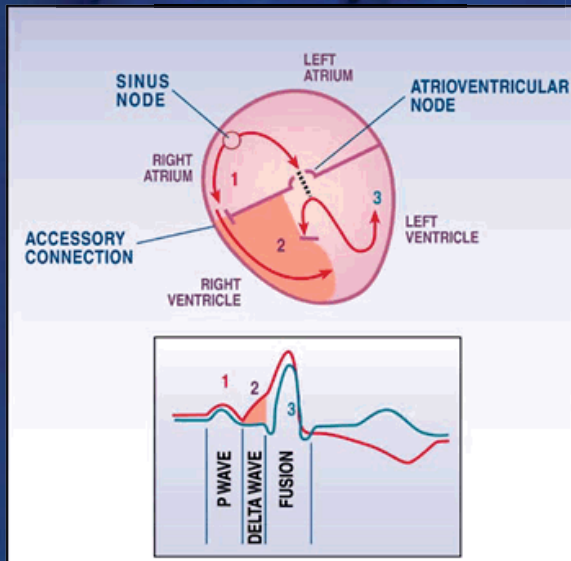

SVT (AV reentry)



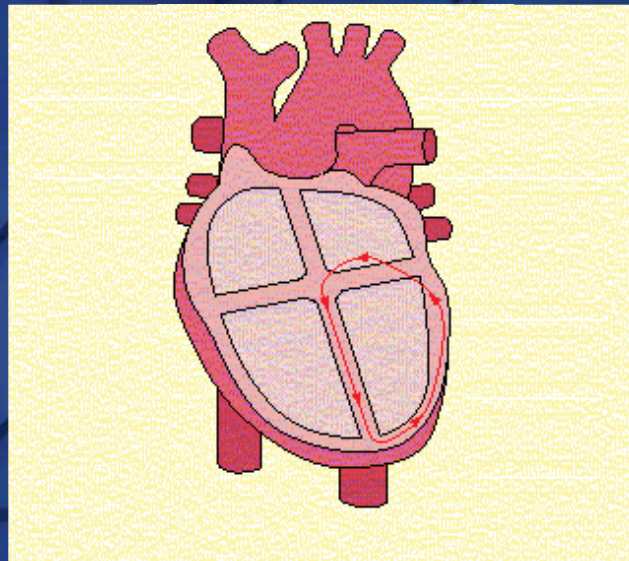

70 yo with CAD



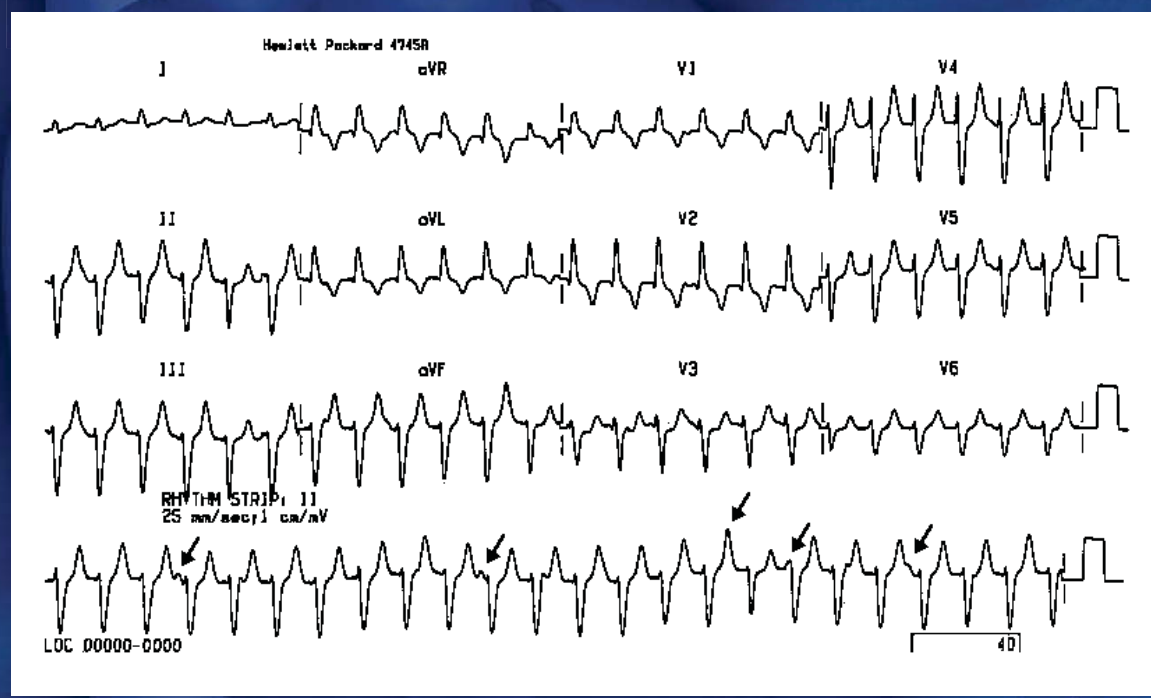

VT vs SVT



70 yo with CAD

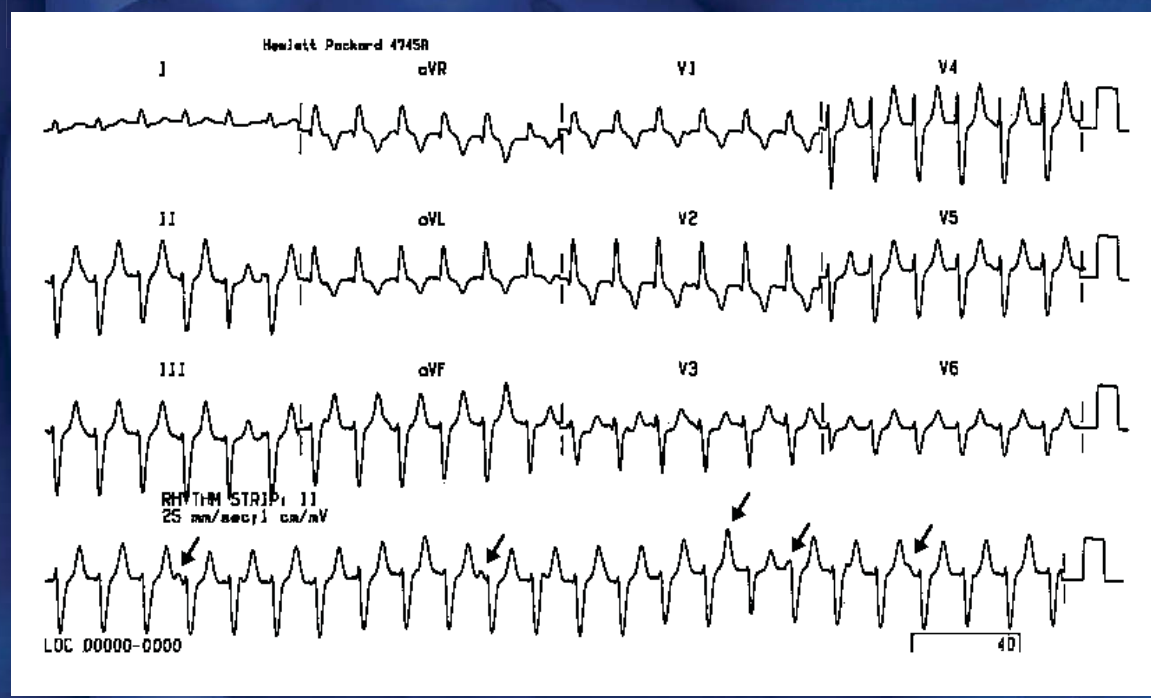

45 yo Male with Shoulder Pain

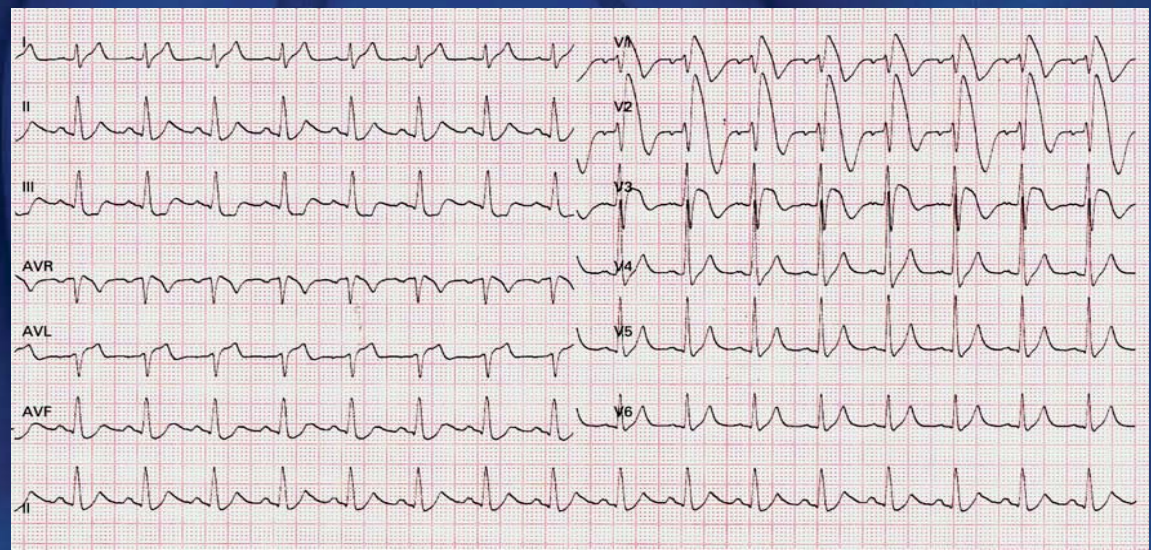

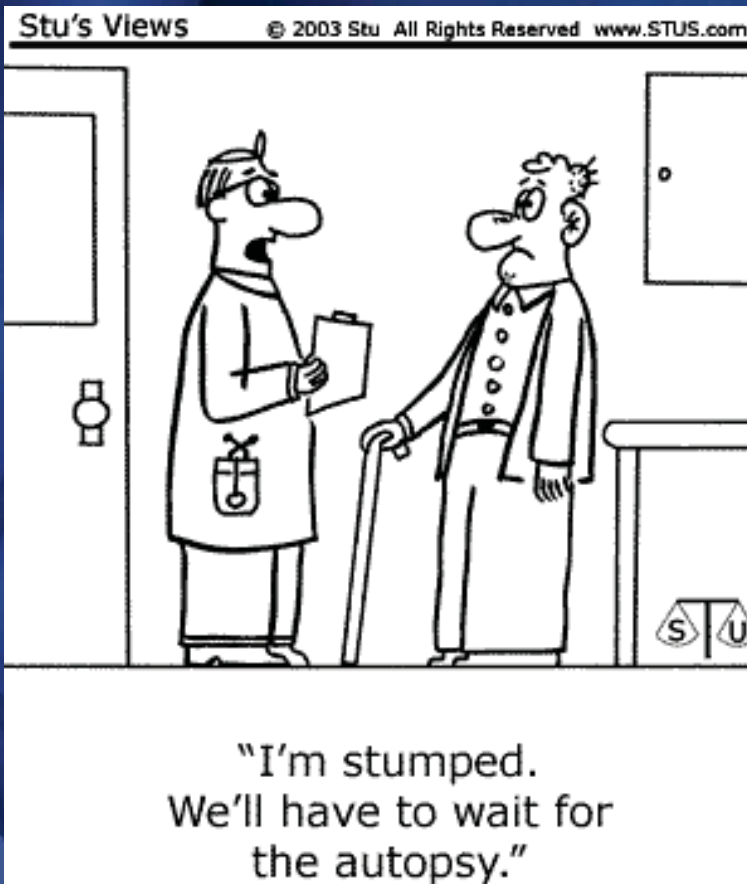

45 yo Male with Shoulder Pain



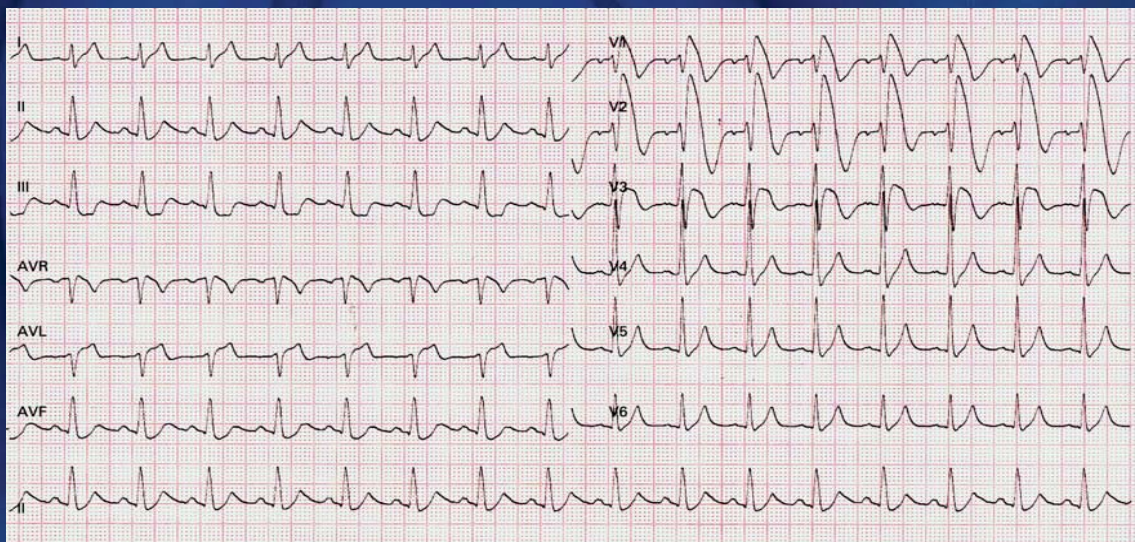

80 yo Female with CP



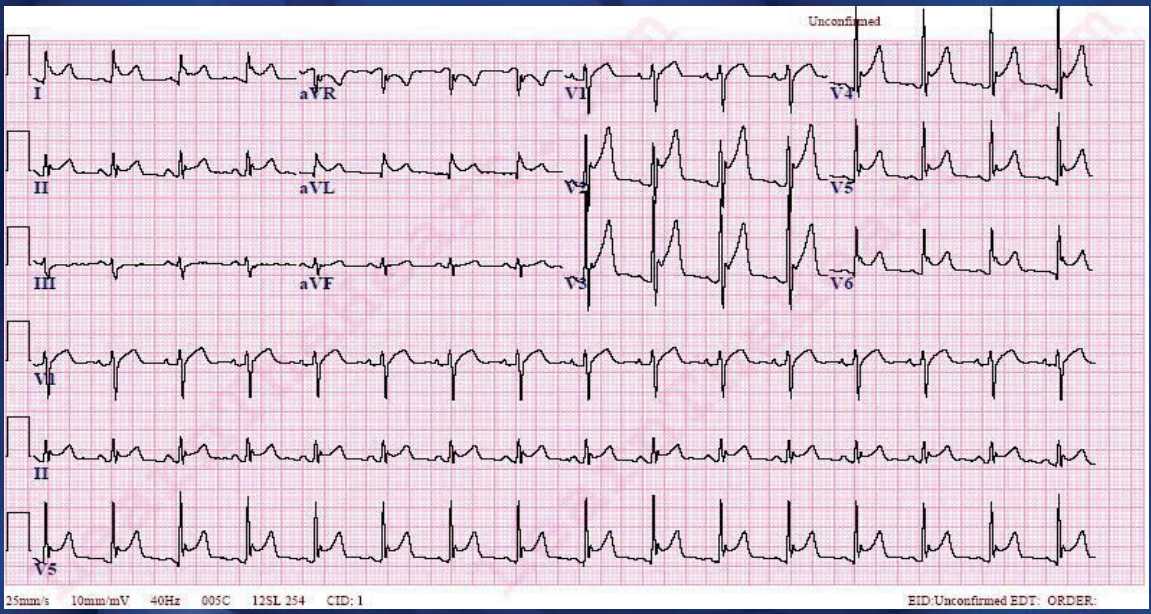

80 yo Female with CP



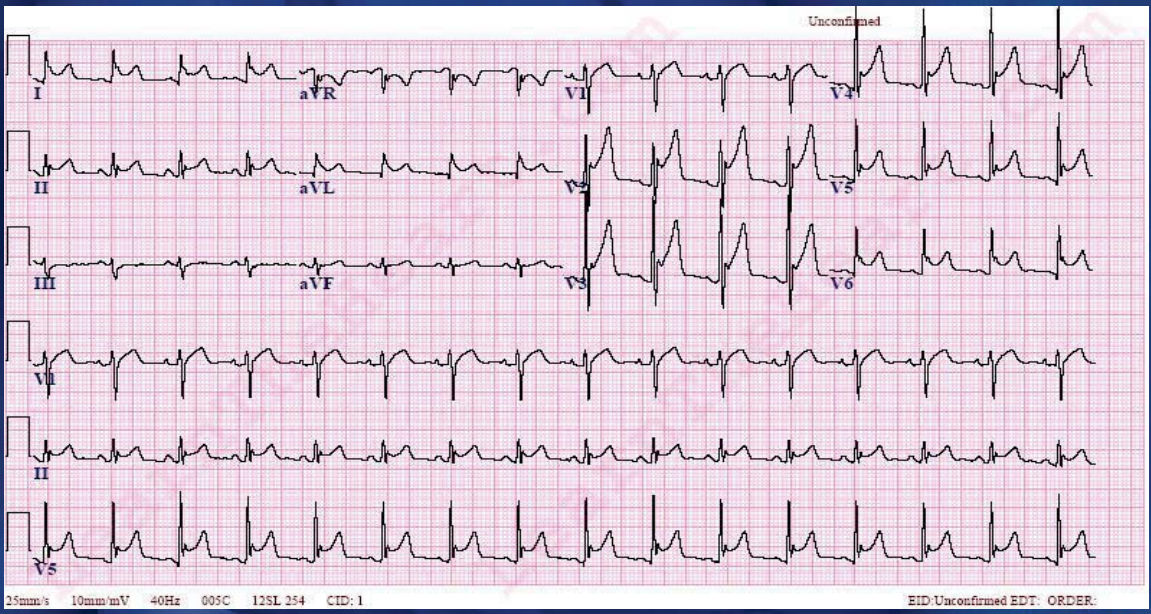

50 yo Unresponsive



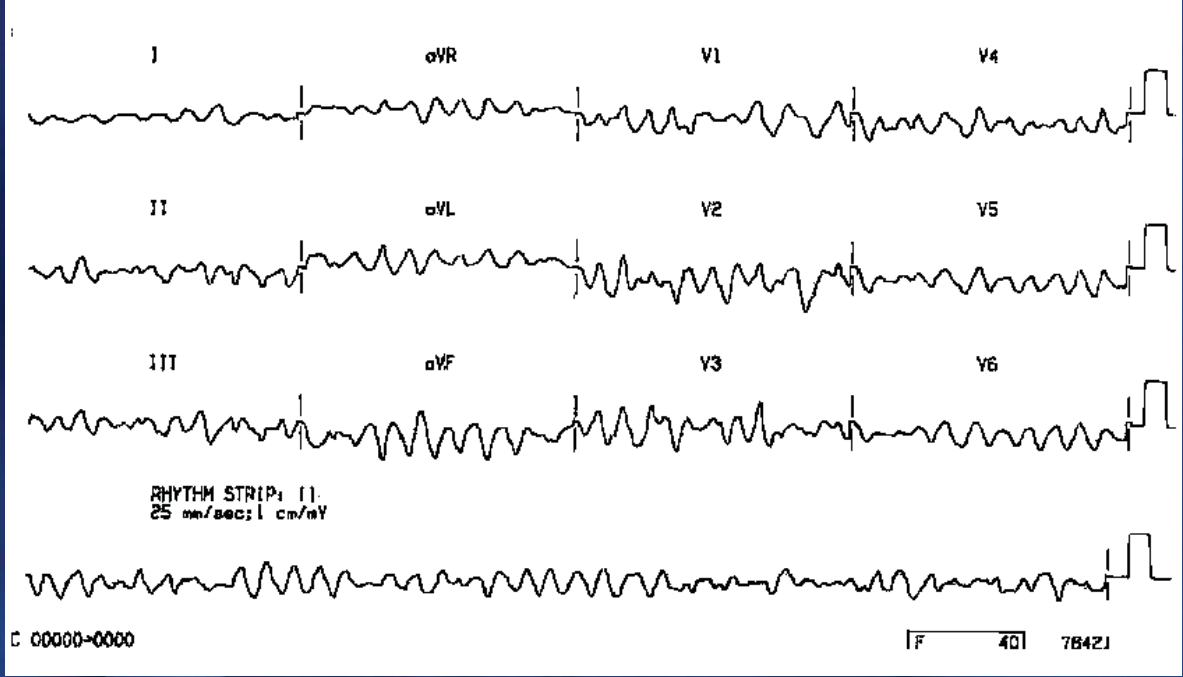

Don't Lose Your Head!



MINNEAPOLIS
HEART
INSTITUTE